The larynx



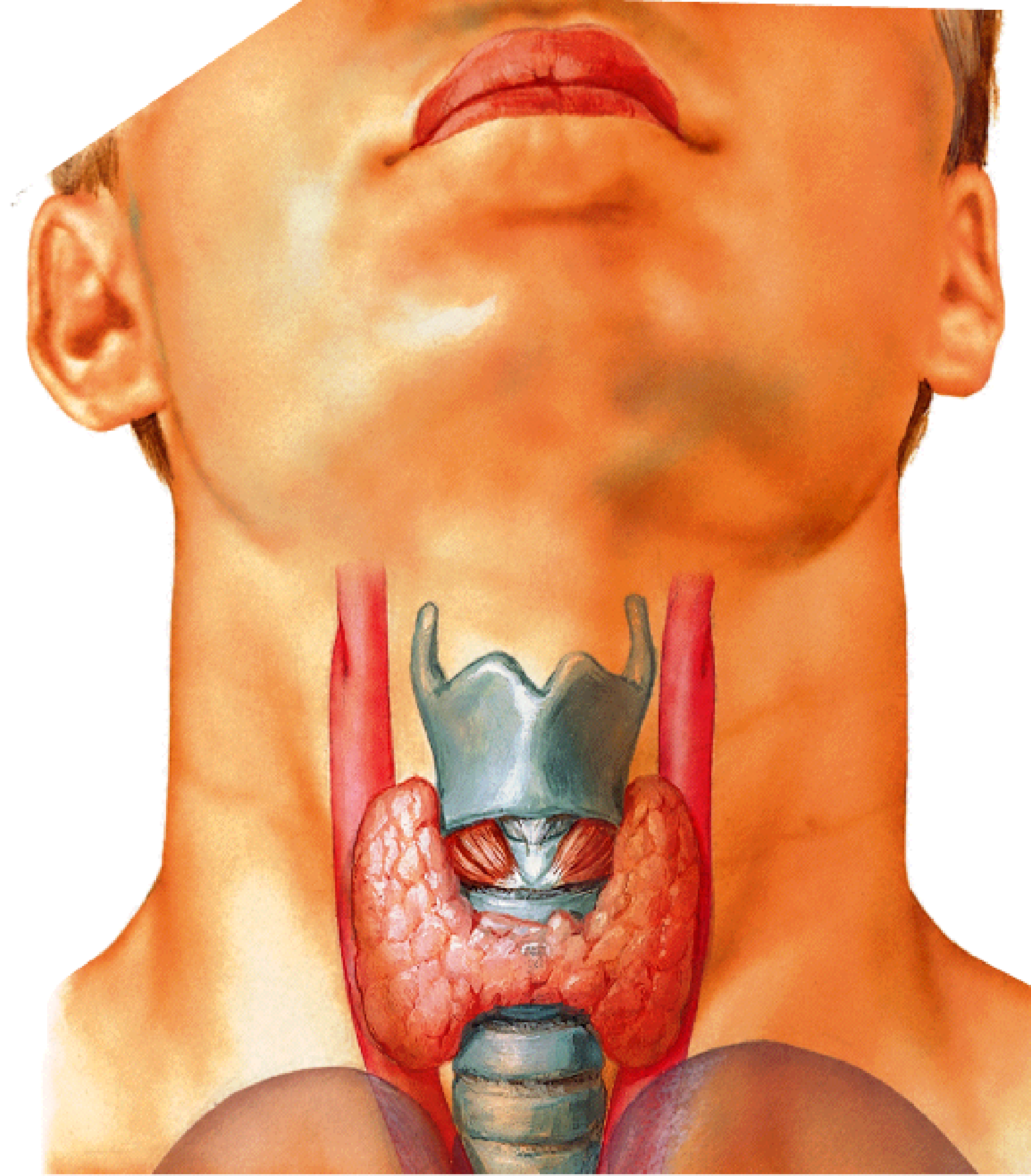

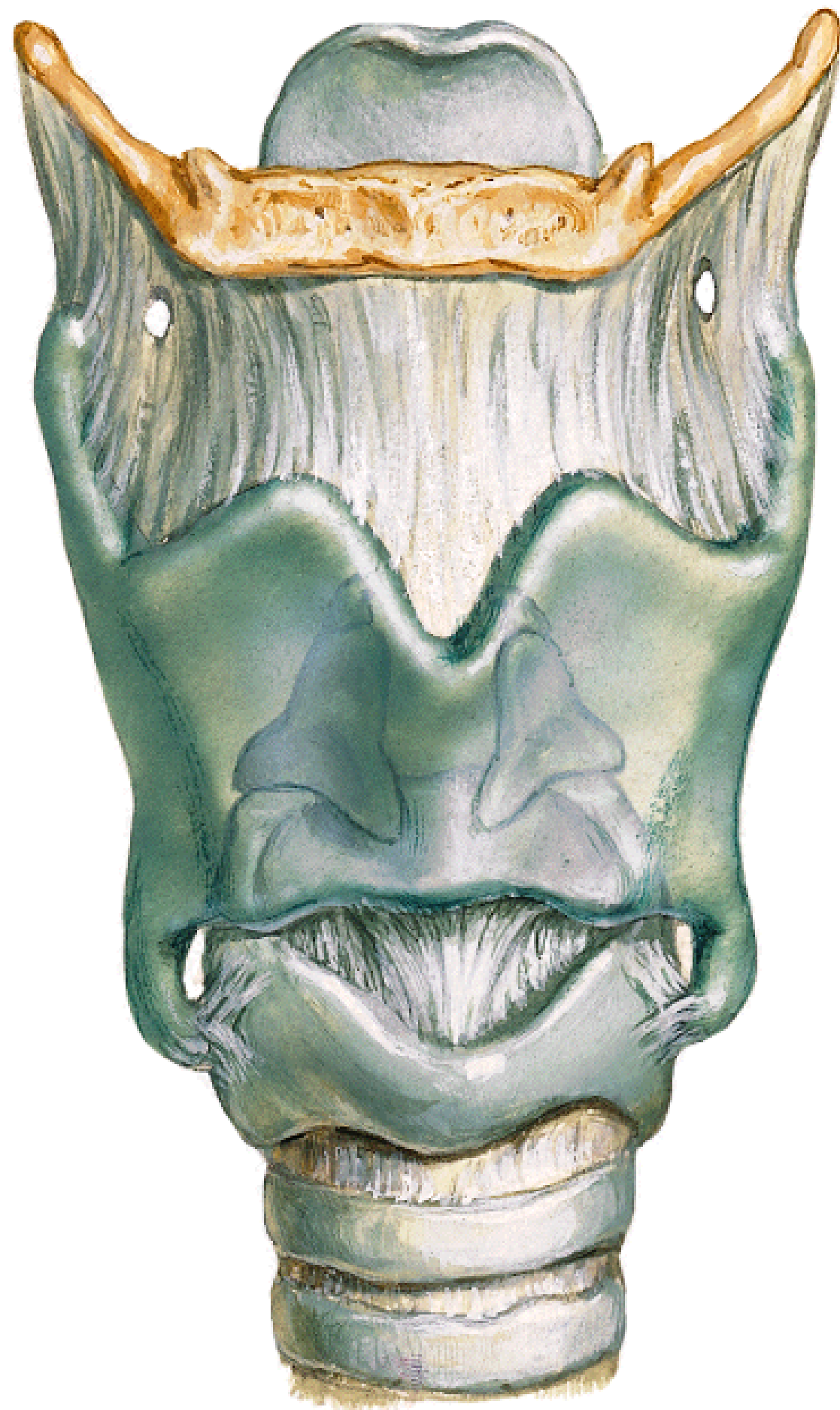

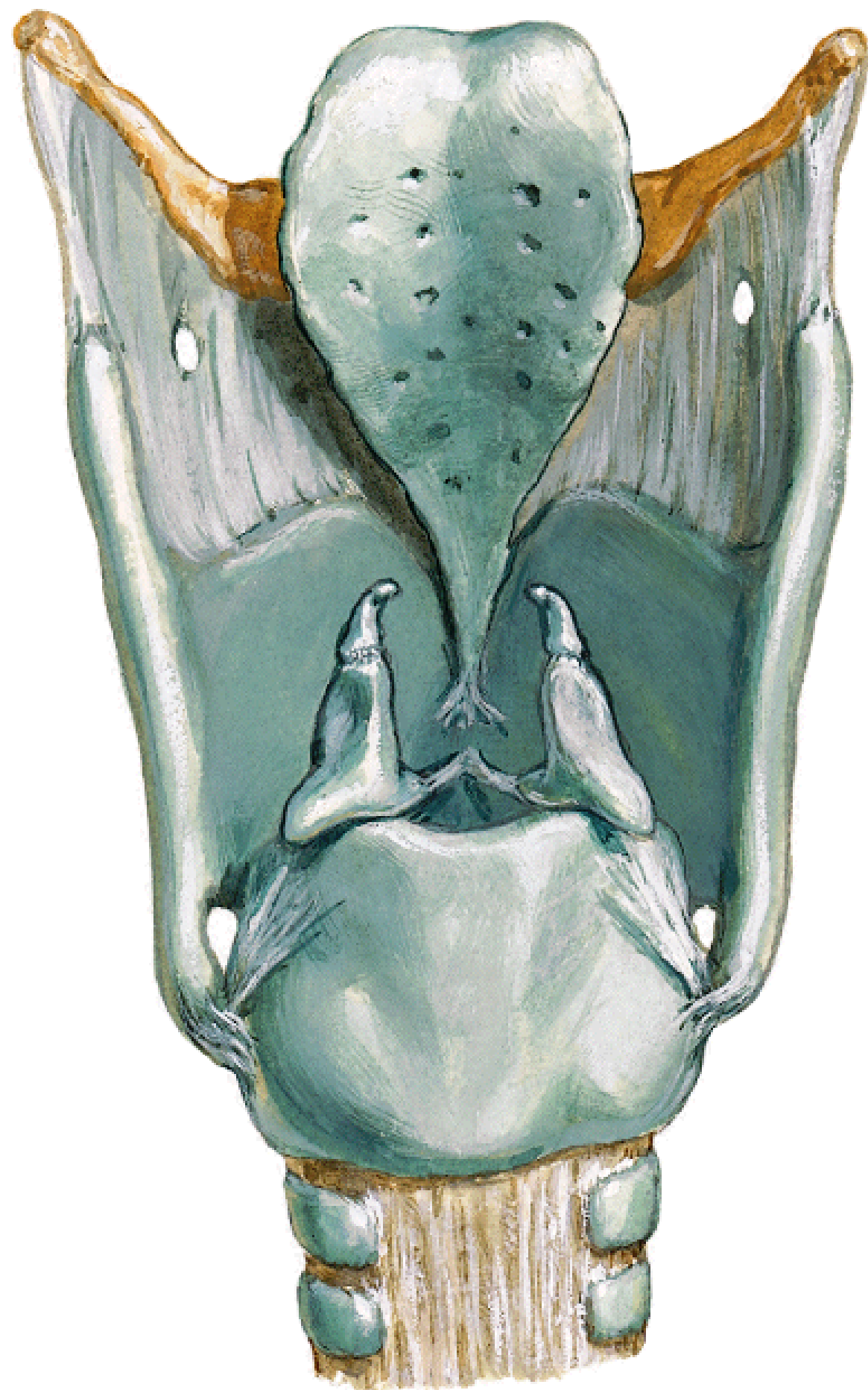

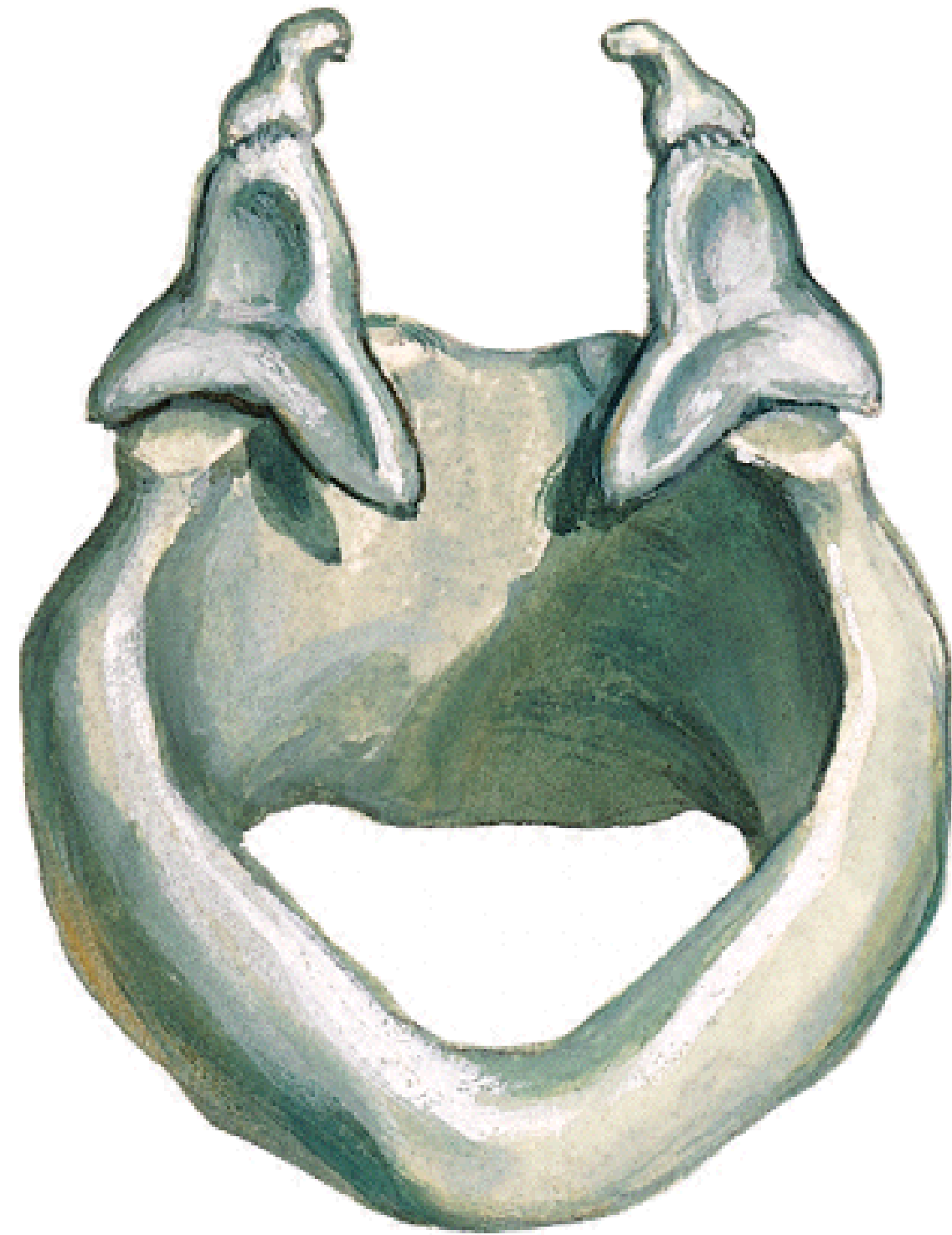

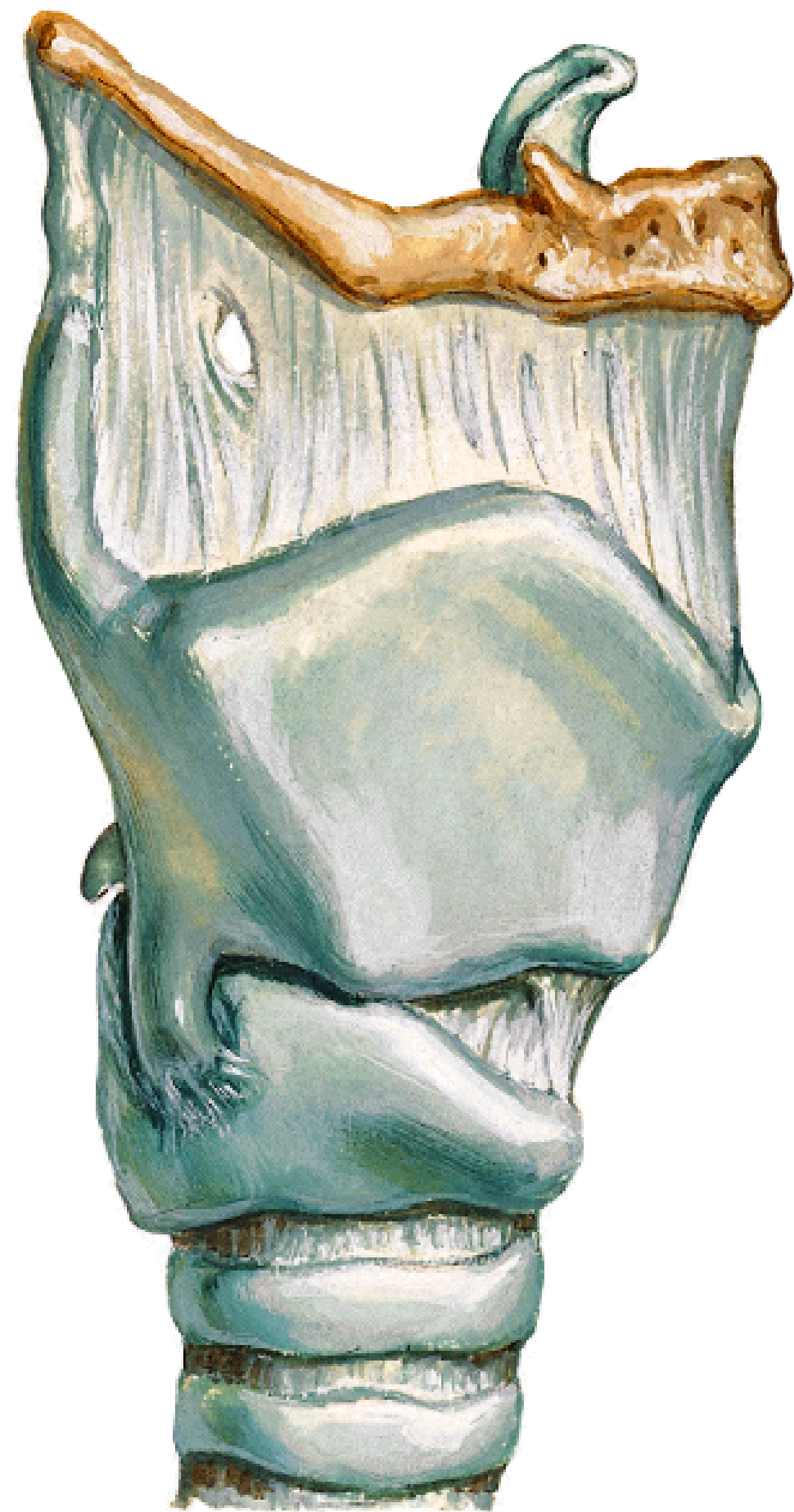

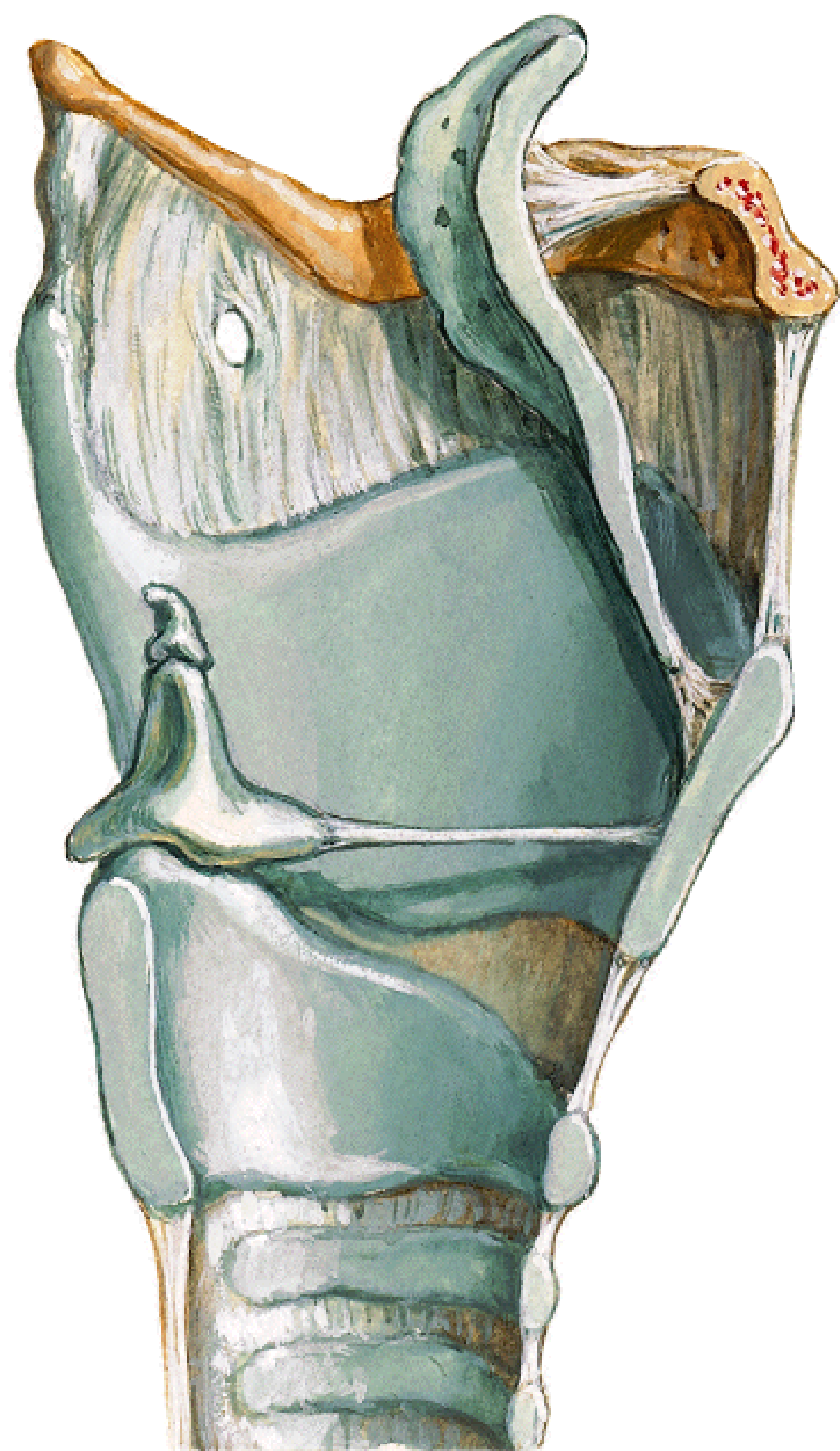

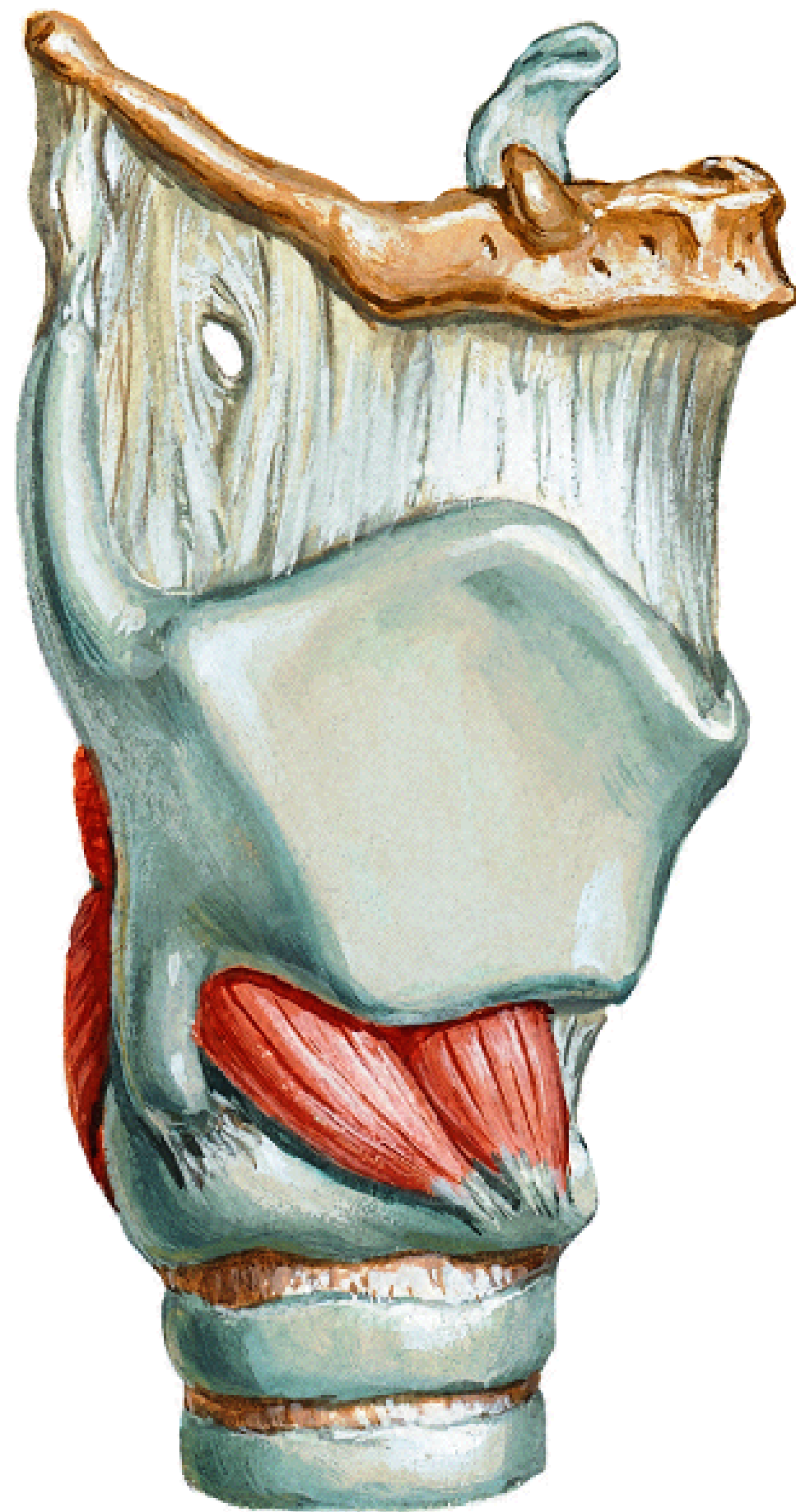

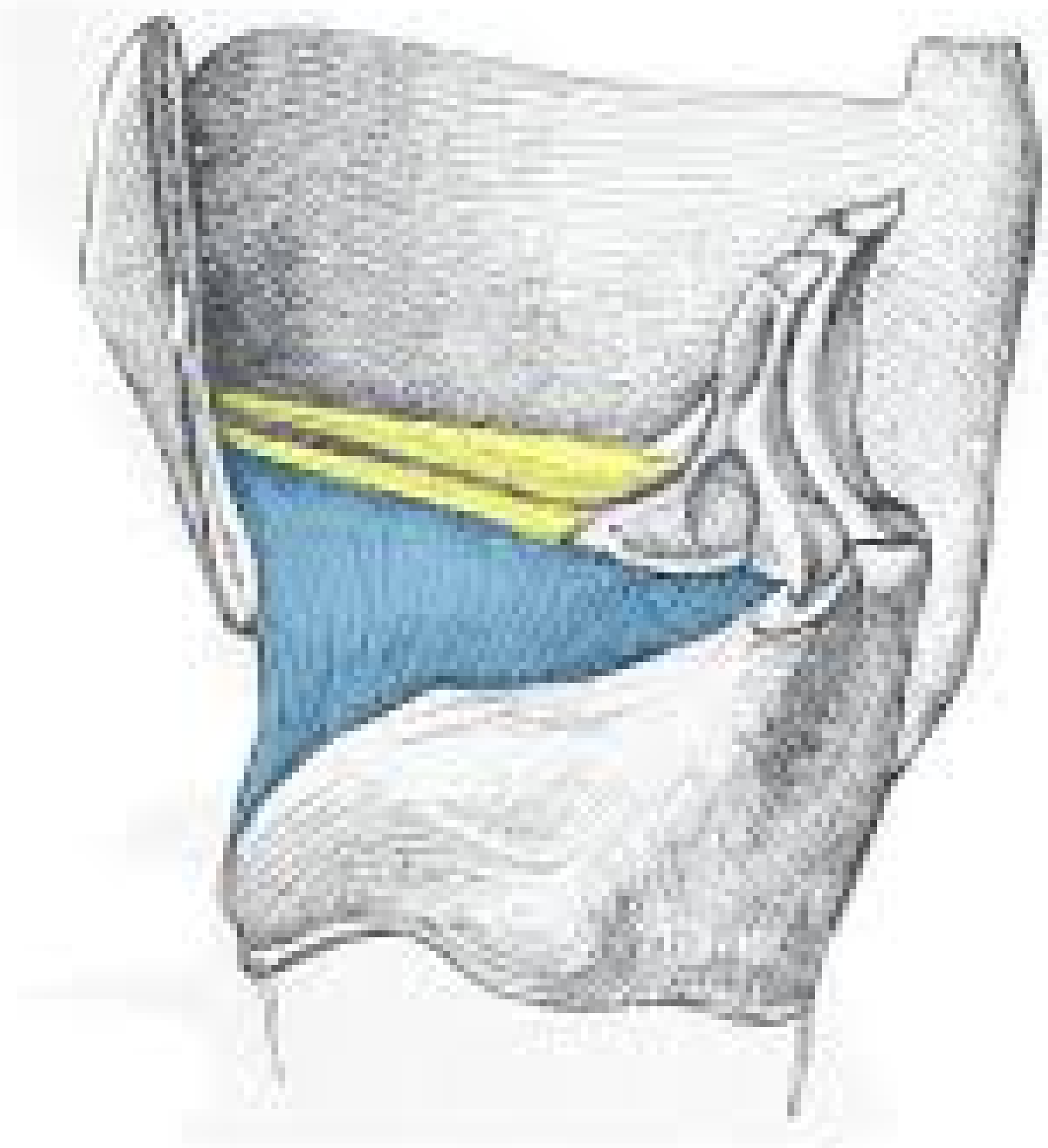

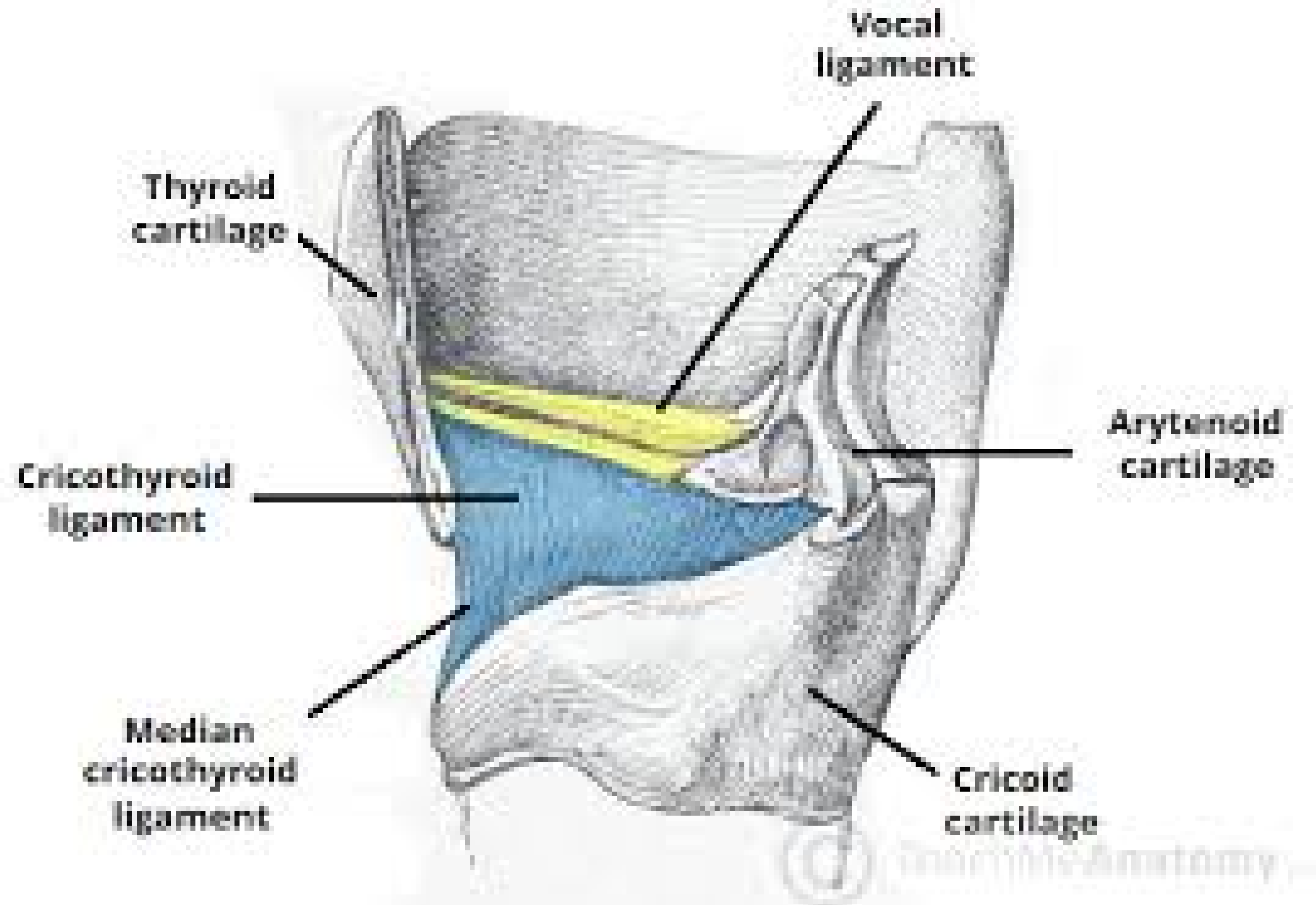

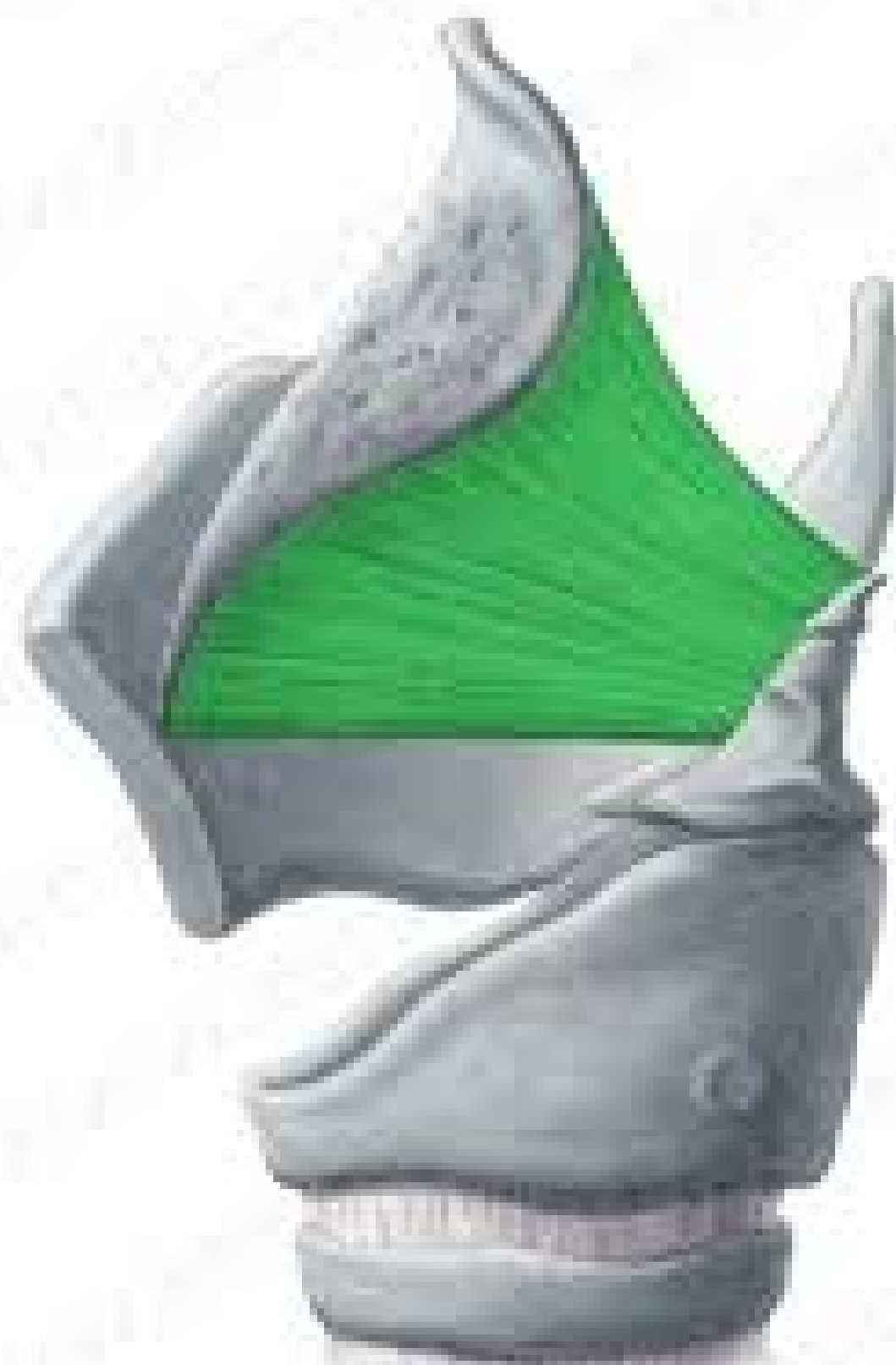

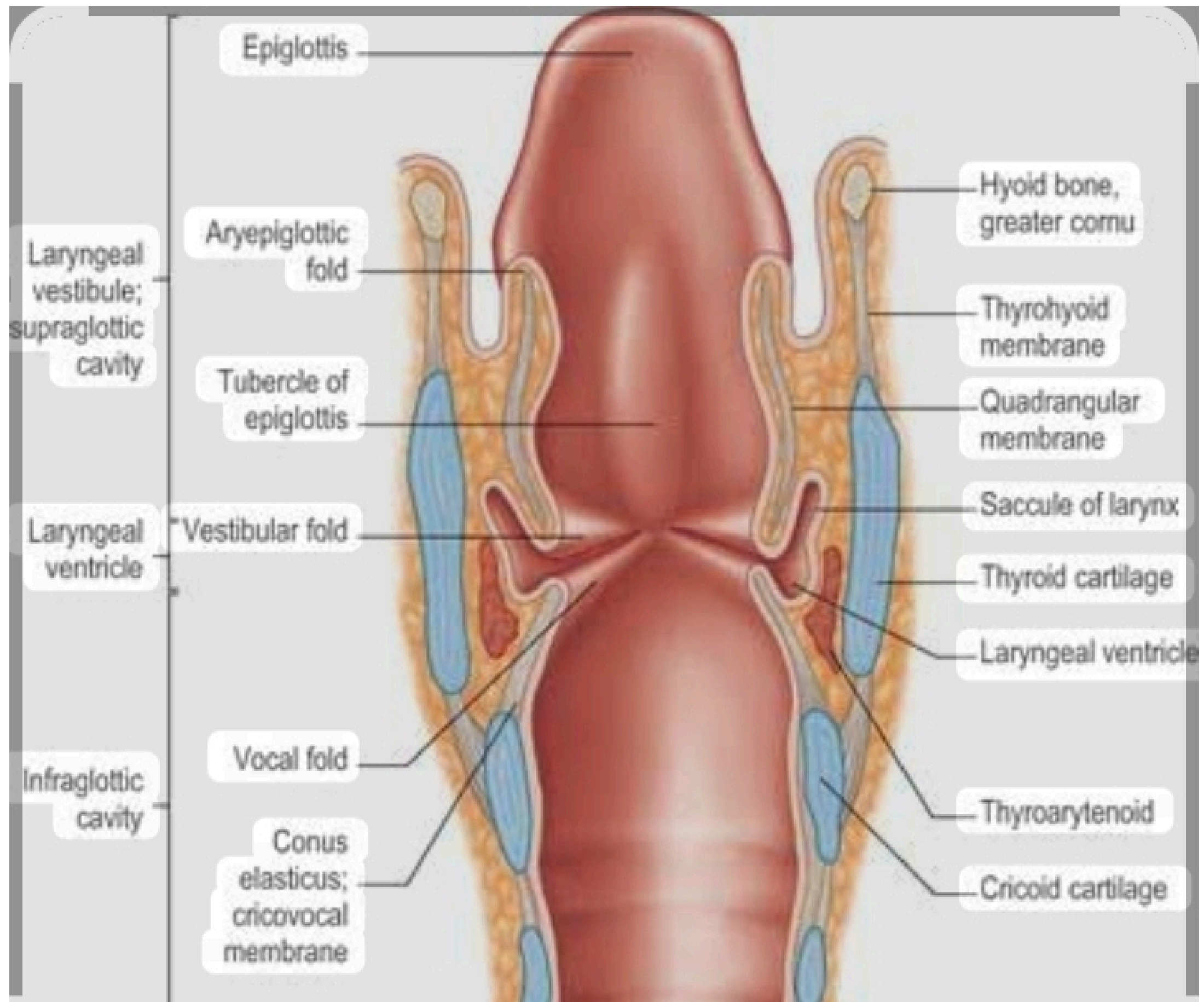

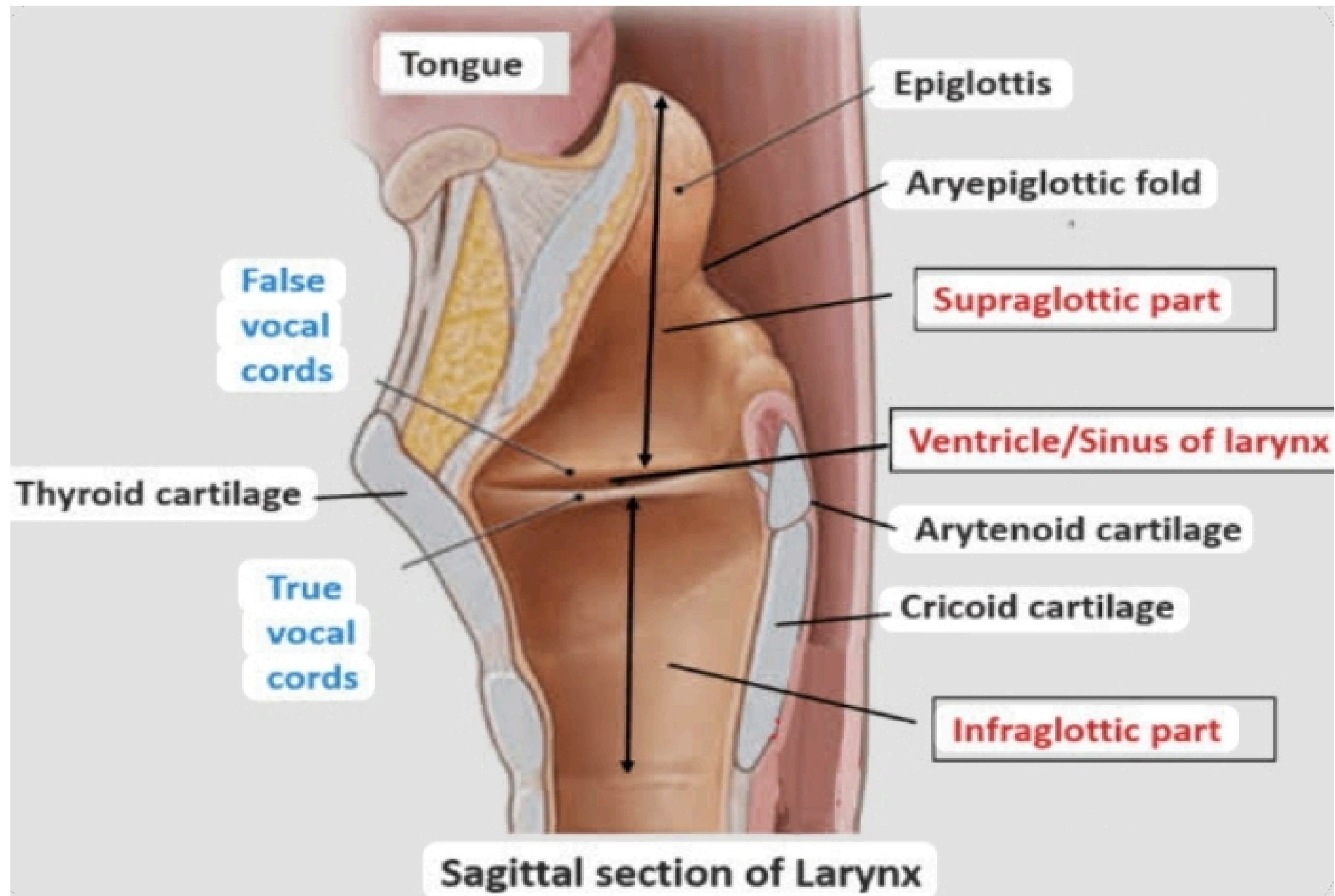

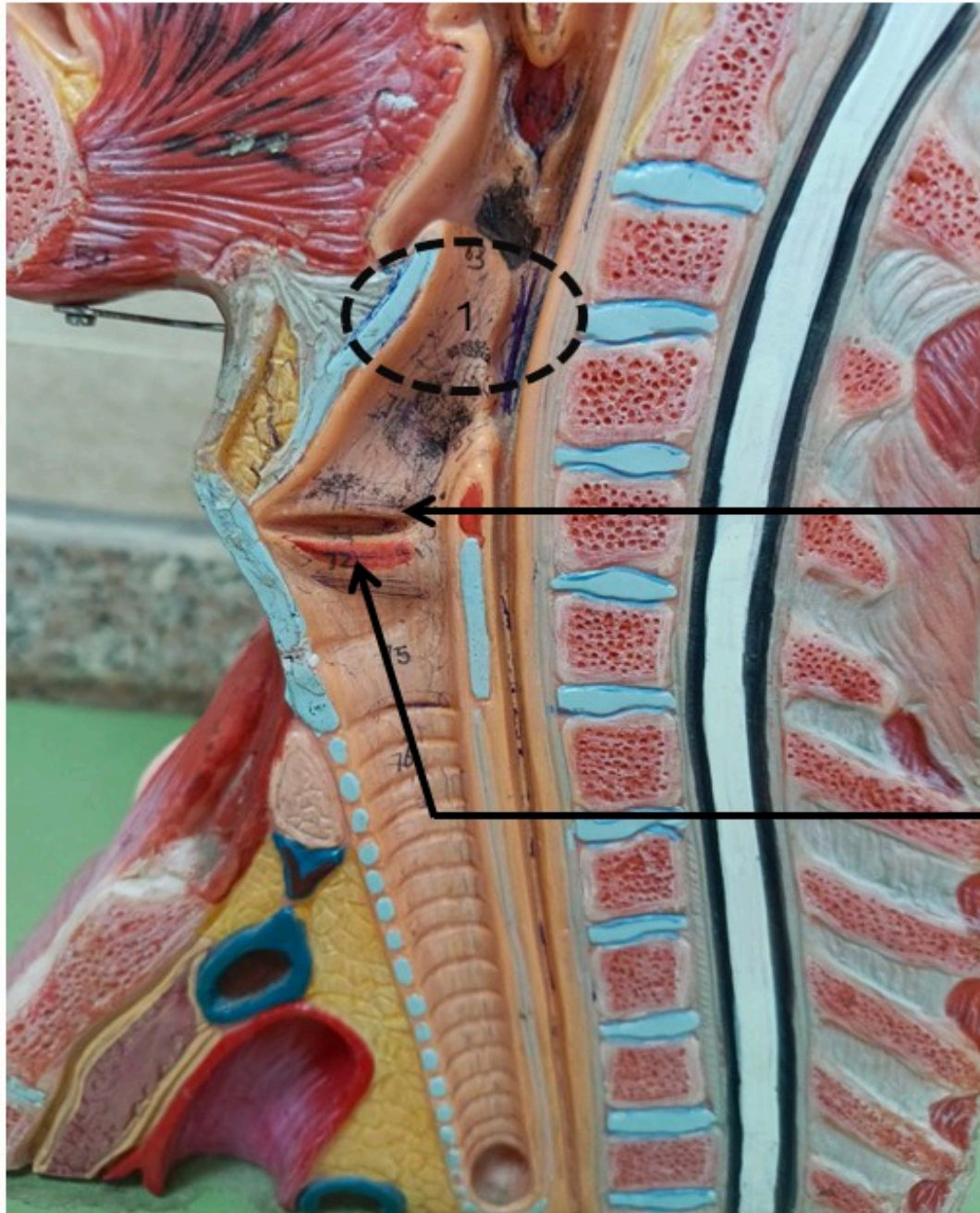

- 1) Laryngeal inlet
- 2) False vocal corde
- 3) True vocal cord



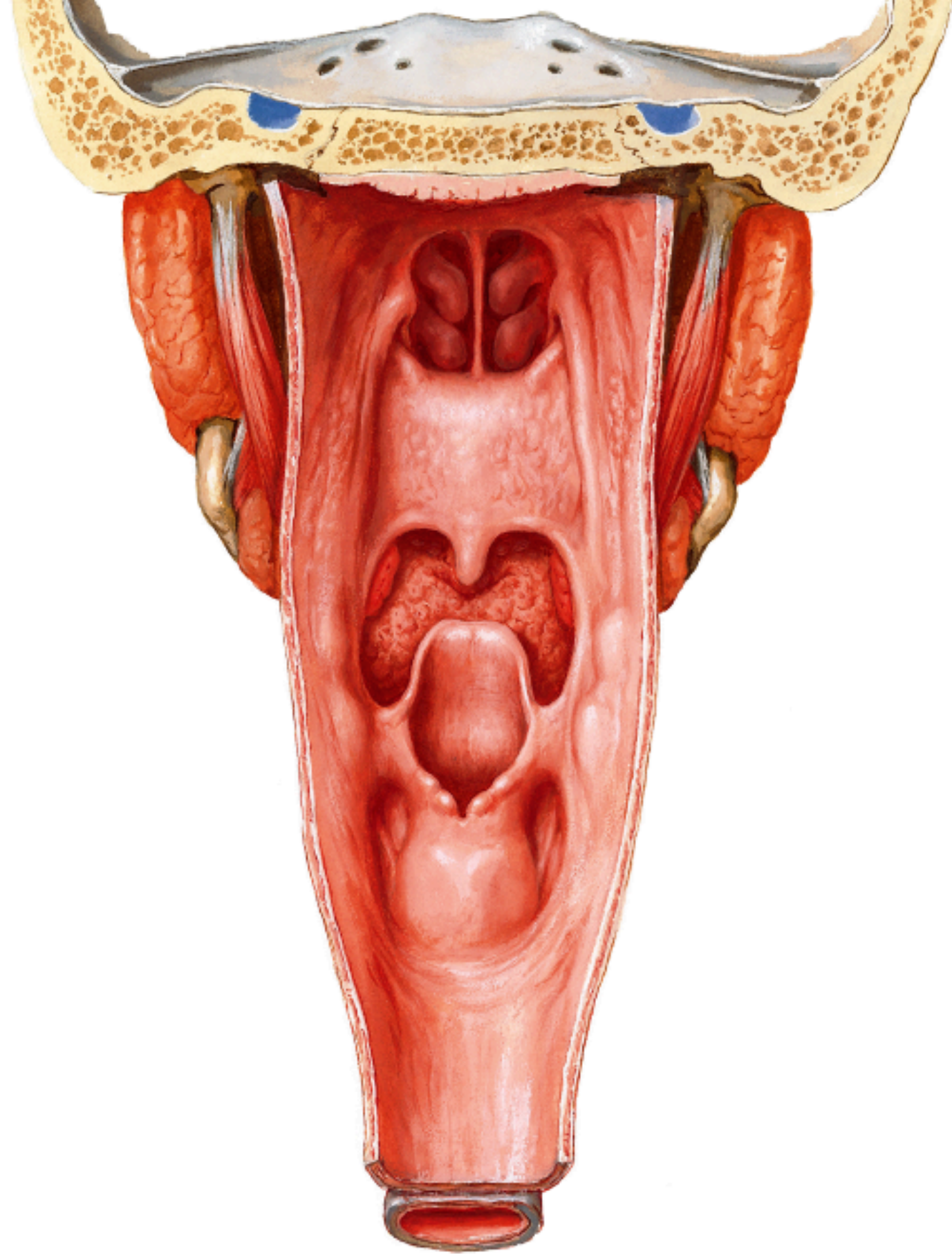

Nasal cavity







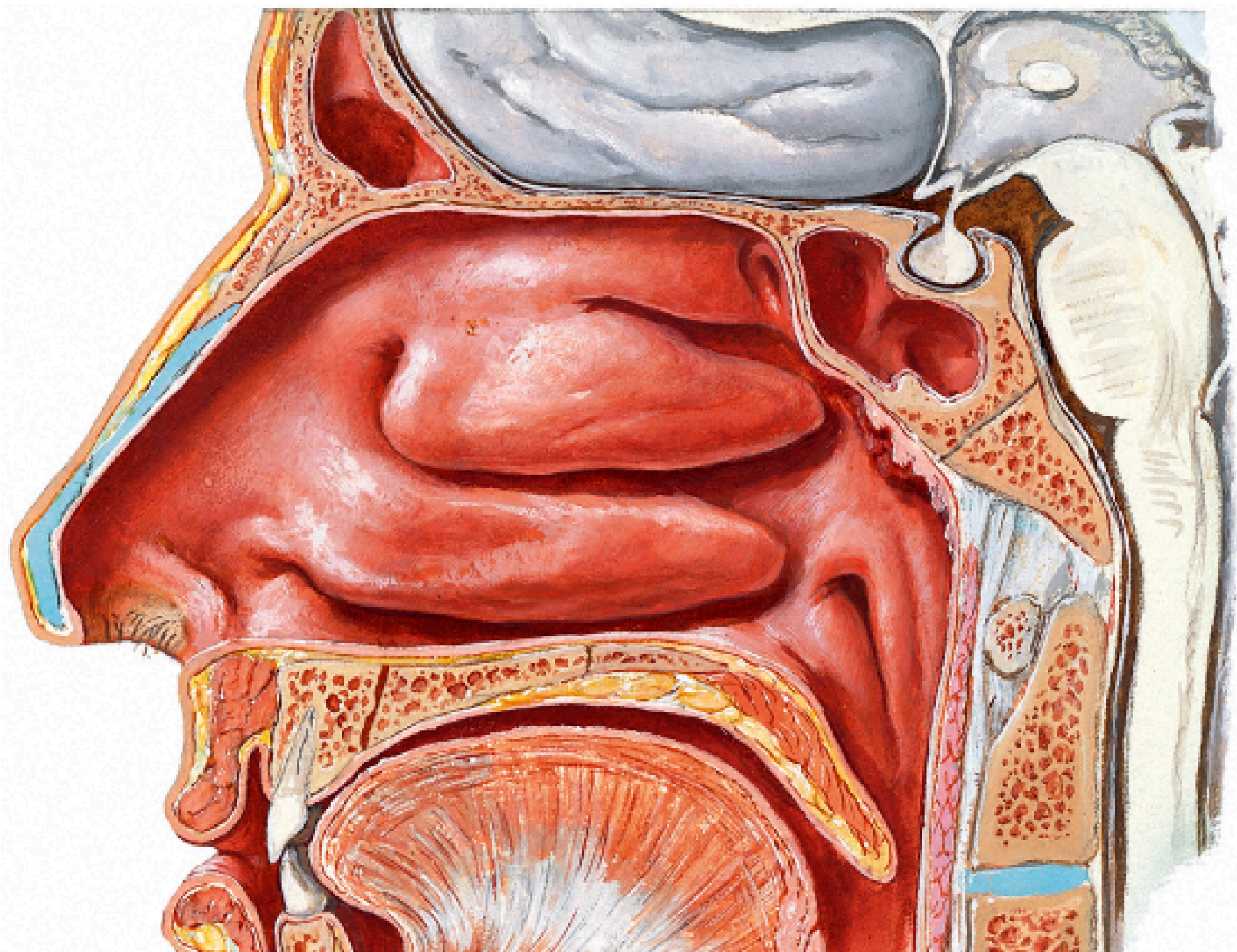

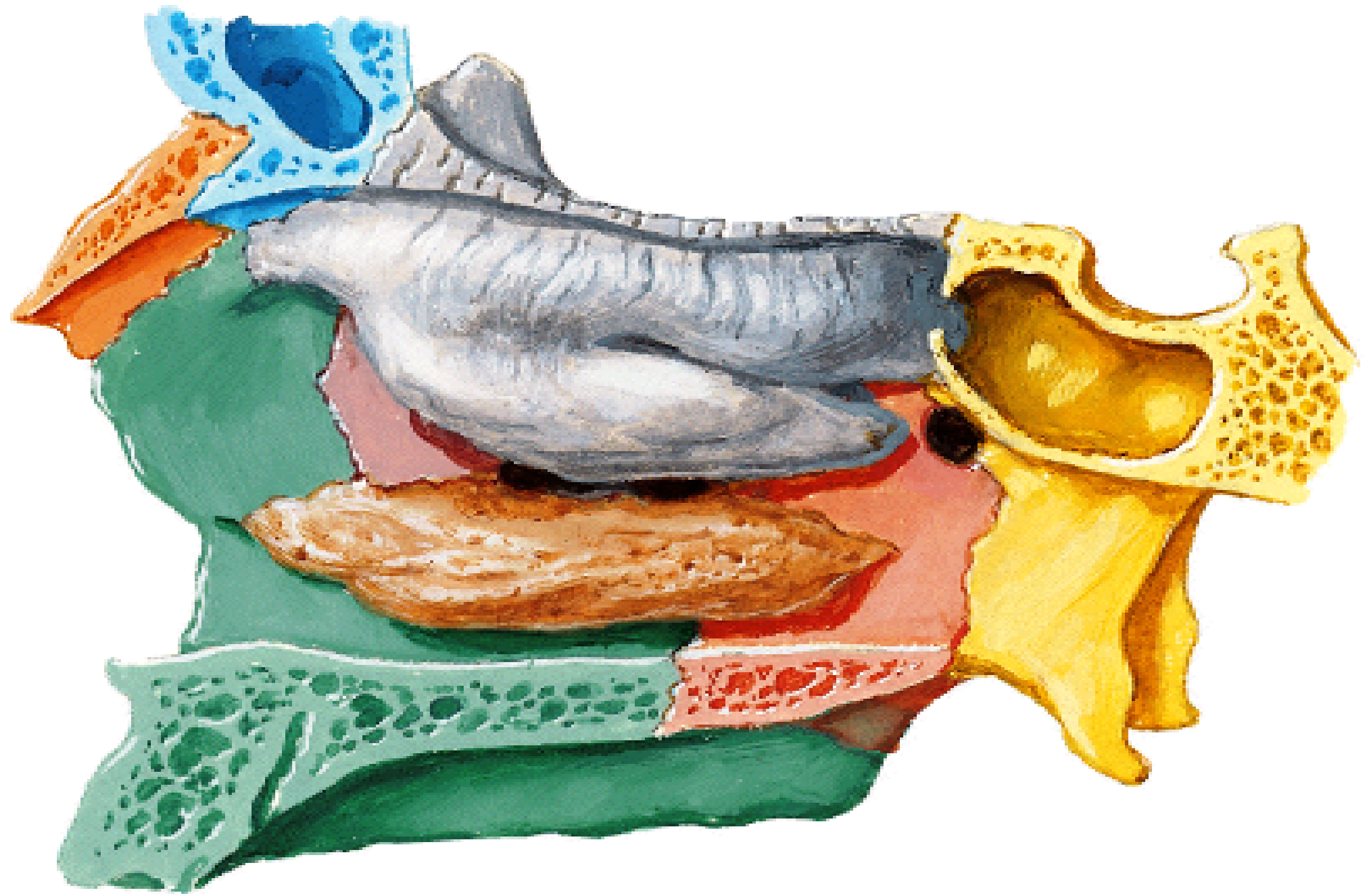

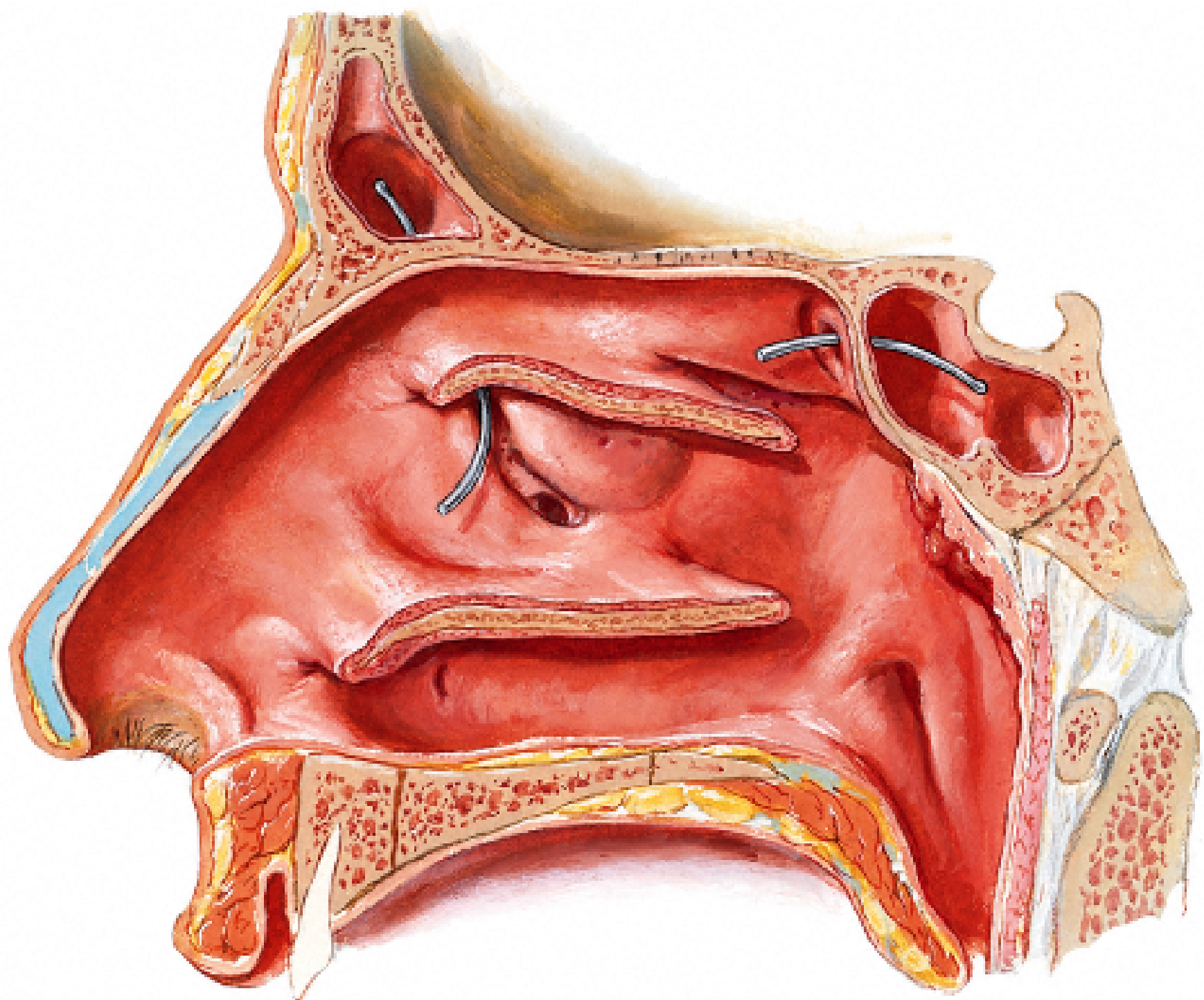

Meatuses & Openings in Lateral Wall of Nose

